

## VISIBLE BODY® Planes and Positions

Most A&P courses, before delving into the good stuff, teach positions and planes. We've put together a quick guide to help you better understand them.

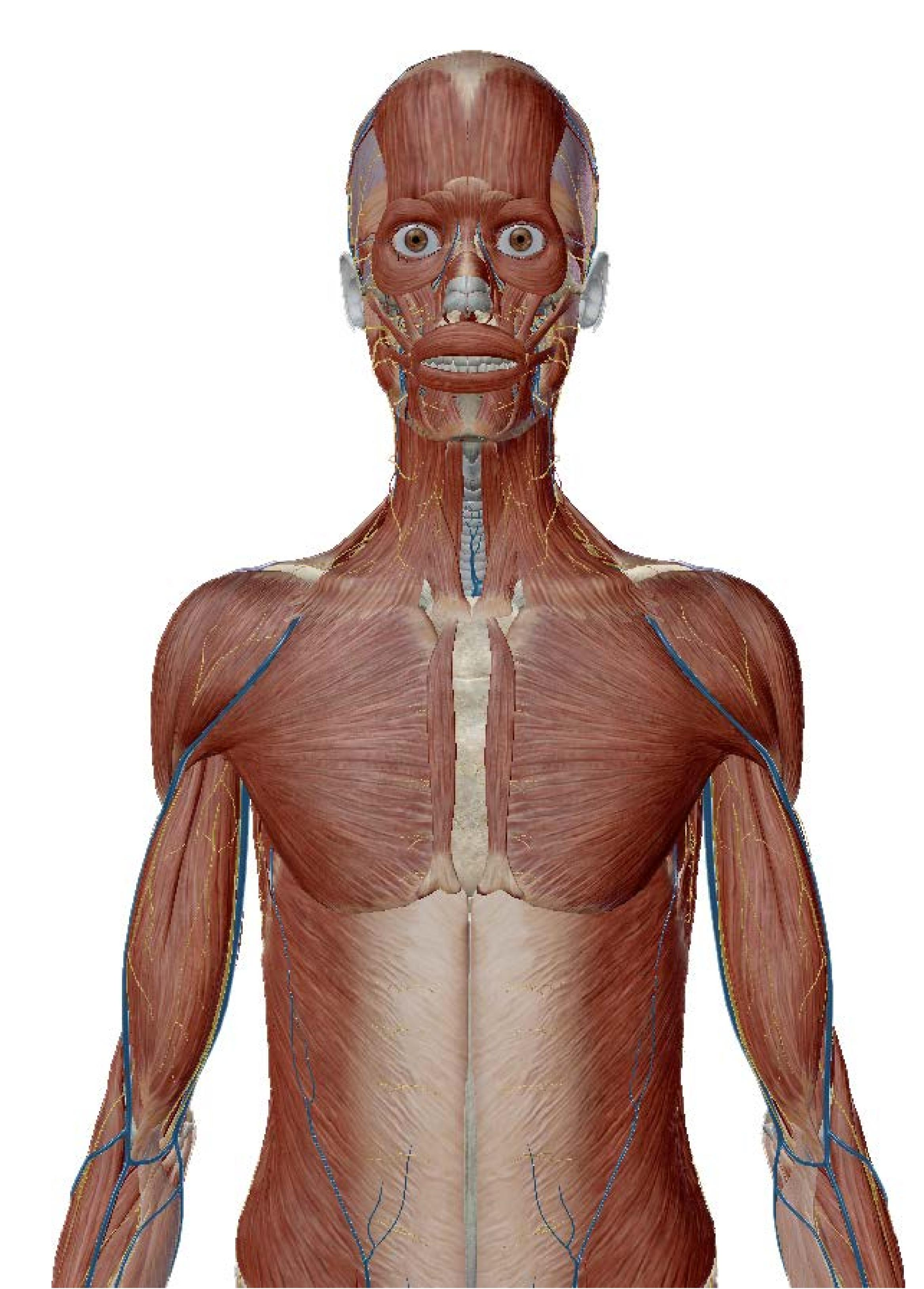

#### A description of any region or part of the body in a specific stance is called the *anatomical position*.

In the anatomical position, the body is upright, directly facing the observer, feet flat and directed forward. The upper limbs are at the body's sides with the palms facing forward.

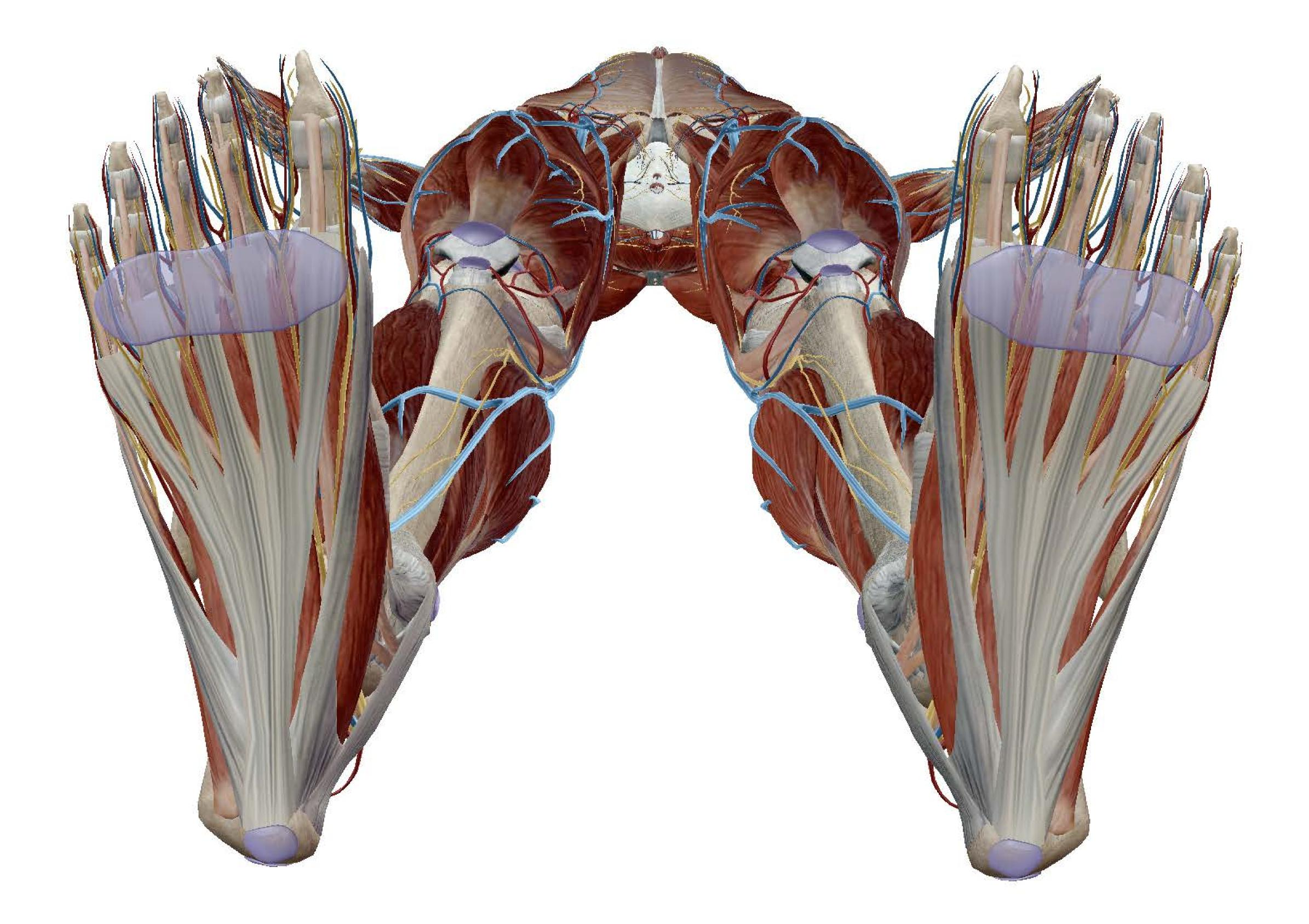

## If the body is lying face up, it is in the **supine position**.

www.visiblebody.com

## If the body is lying face down, it is in the **prone position**.

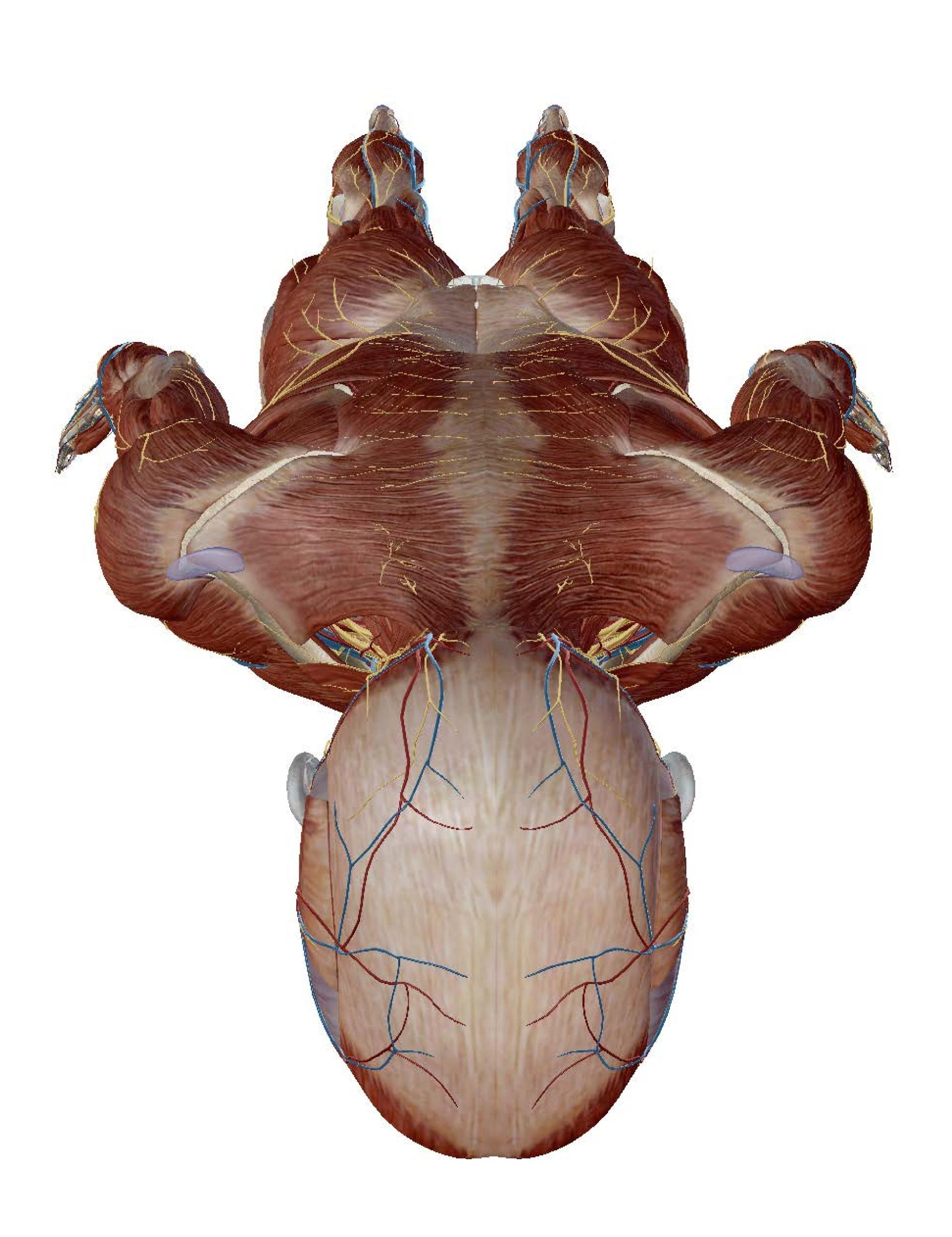

#### Directional terms are words used to describe the position of one body relative to another.

Many directional terms are grouped in pairs that have opposite meanings (ex: anterior-posterior), or are grouped together to have combined meanings (ex: anterosuperior).

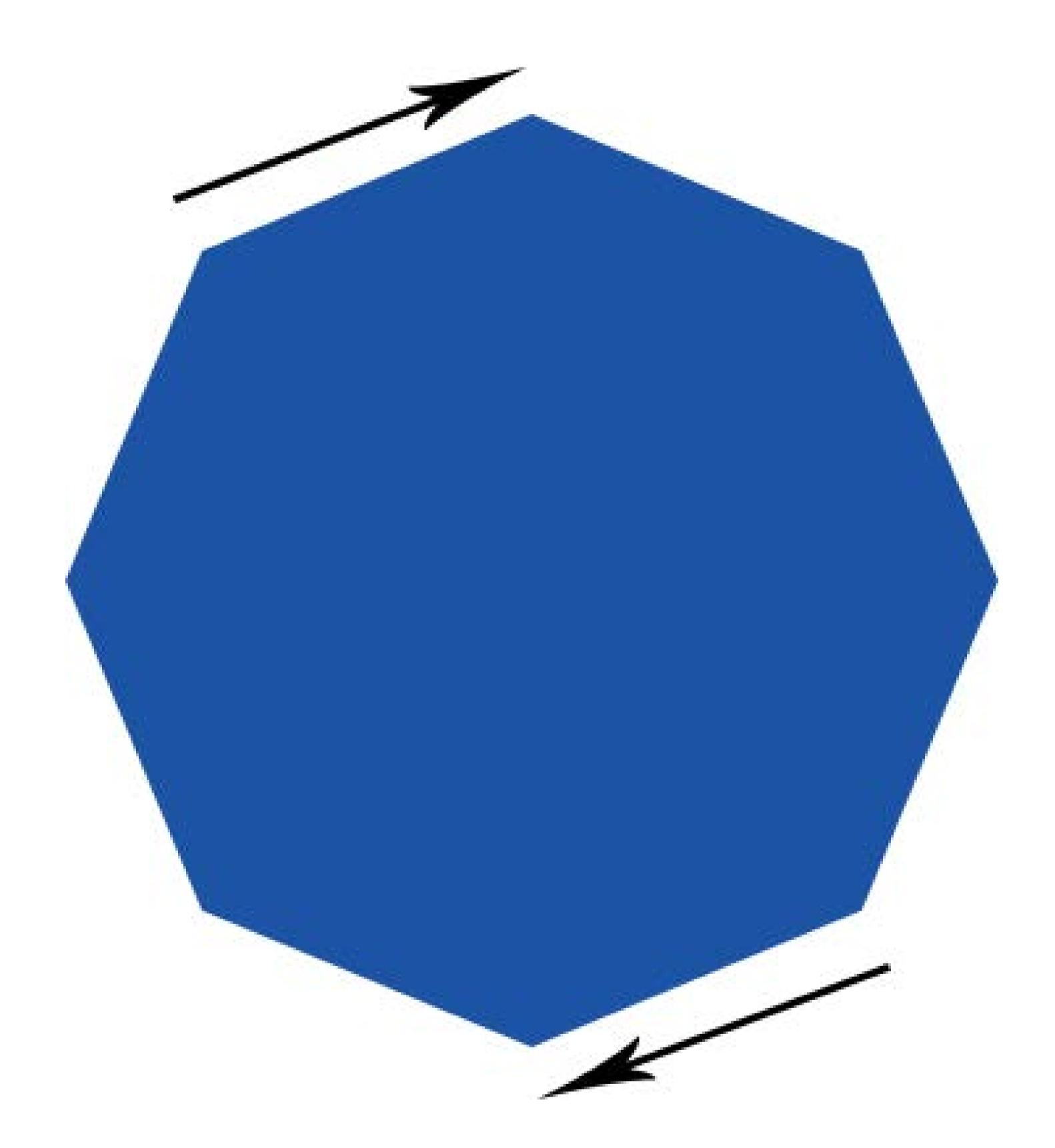

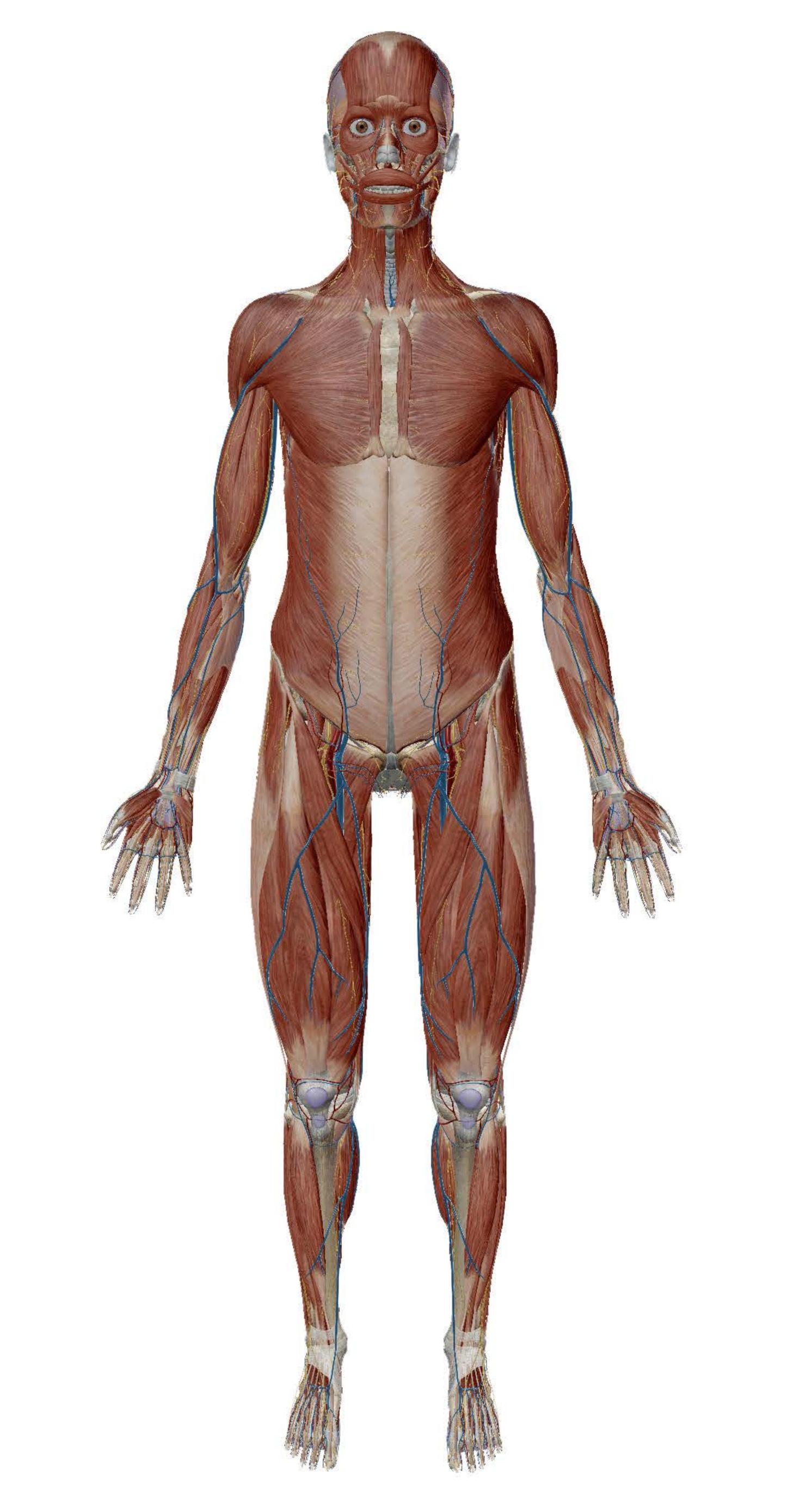

#### Anterior view: At or near the front of the body.



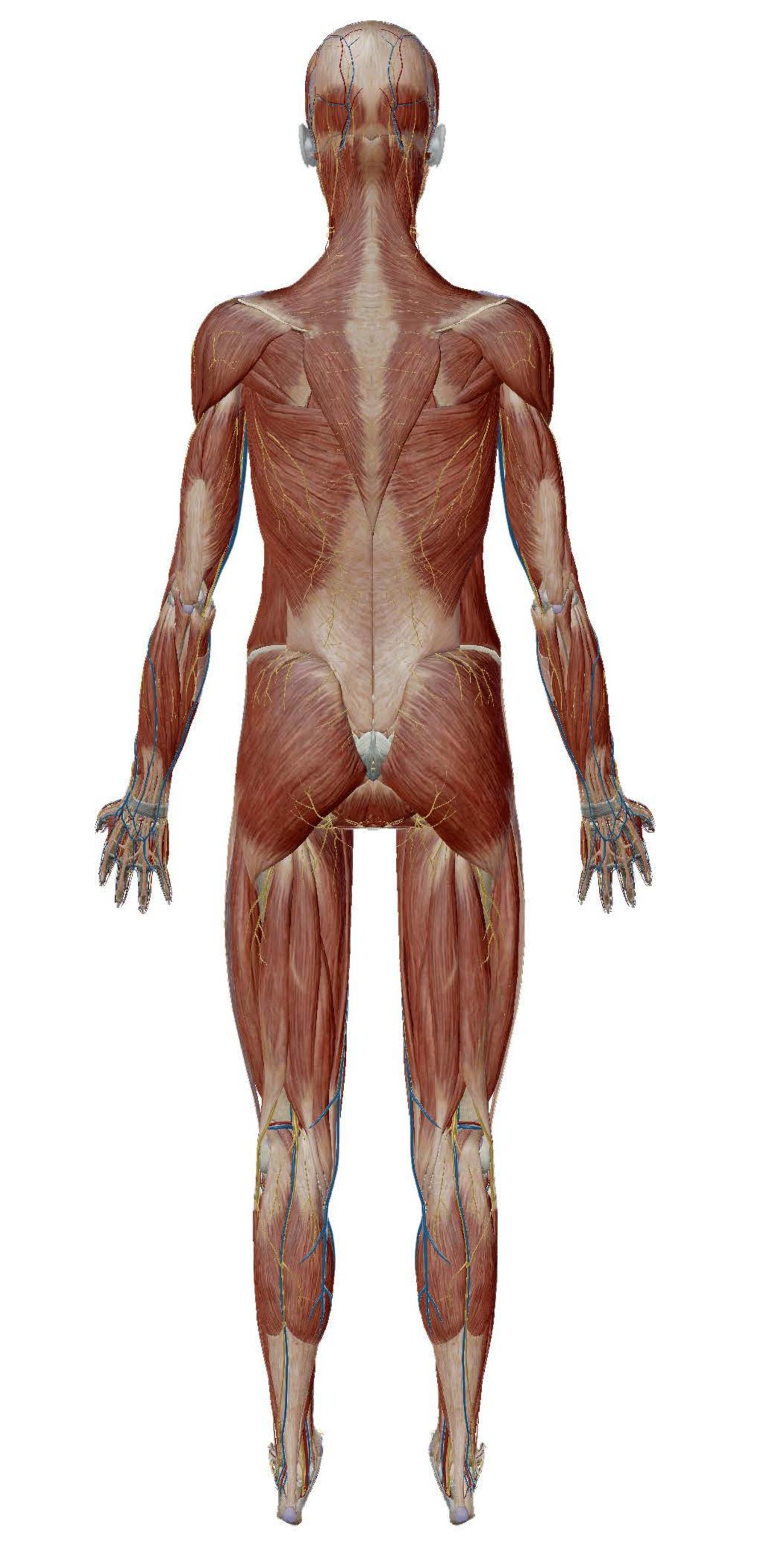

#### **Posterior view:** At or near the back of the body.

## Midline: the imaginary line that divides the body into right and left halves.

Medial: Nearer to midline

#### Lateral: Away from midline

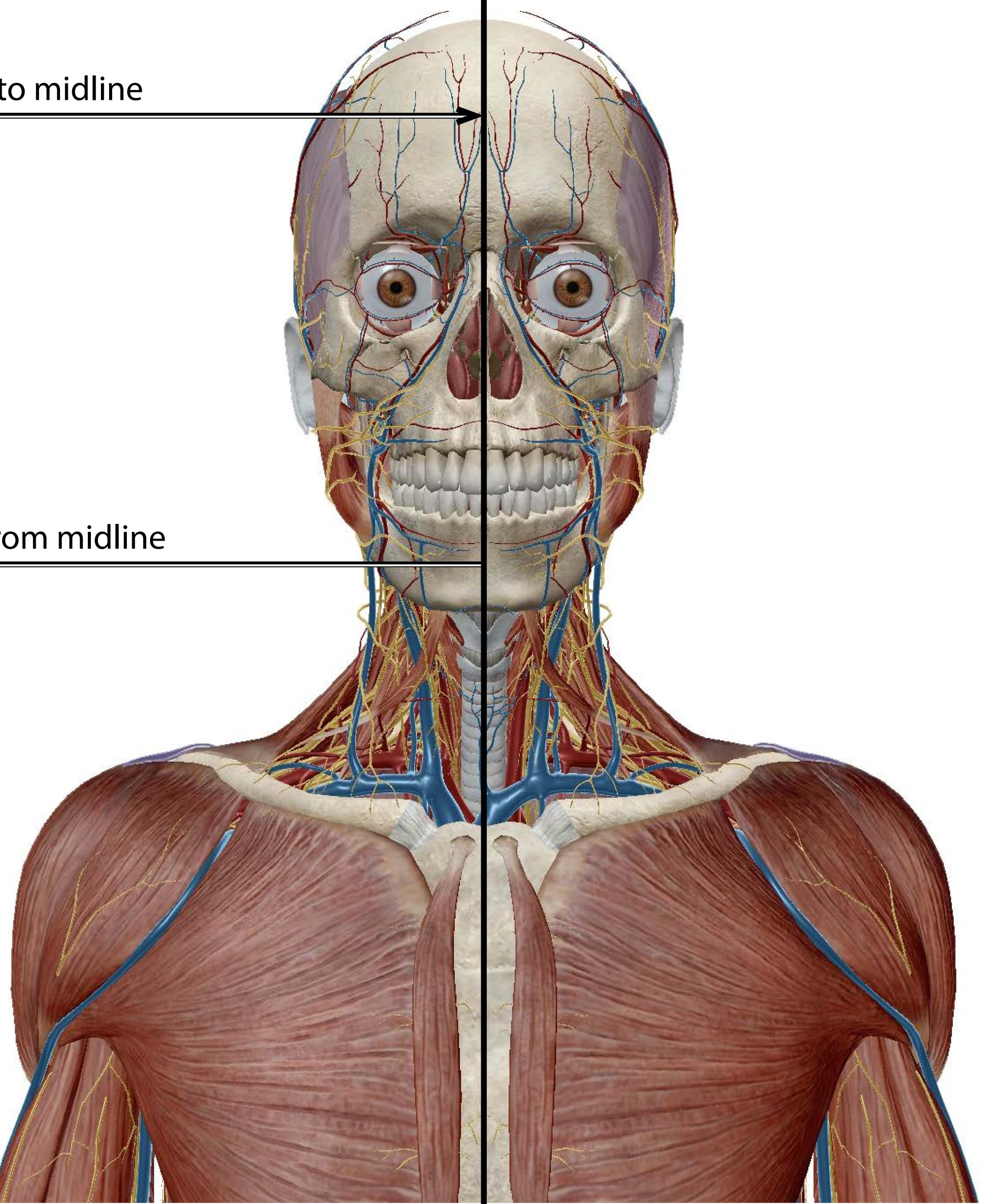

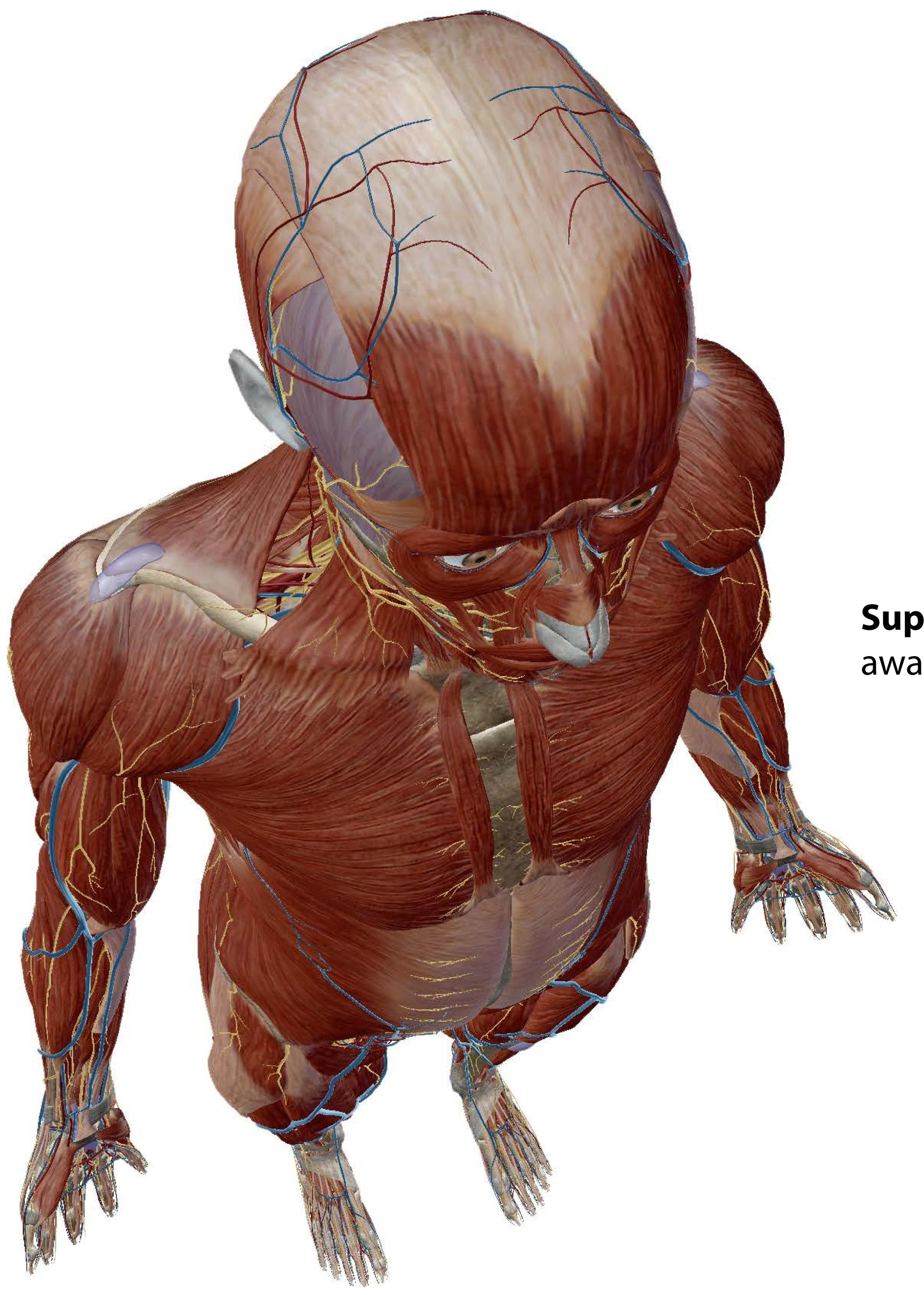

Superior view: Situated toward the head and further away from the feet; the upper part of a structure.

## the lower part of a structure.

www.visiblebody.com

Inferior view: Situated nearer to the feet than the head;

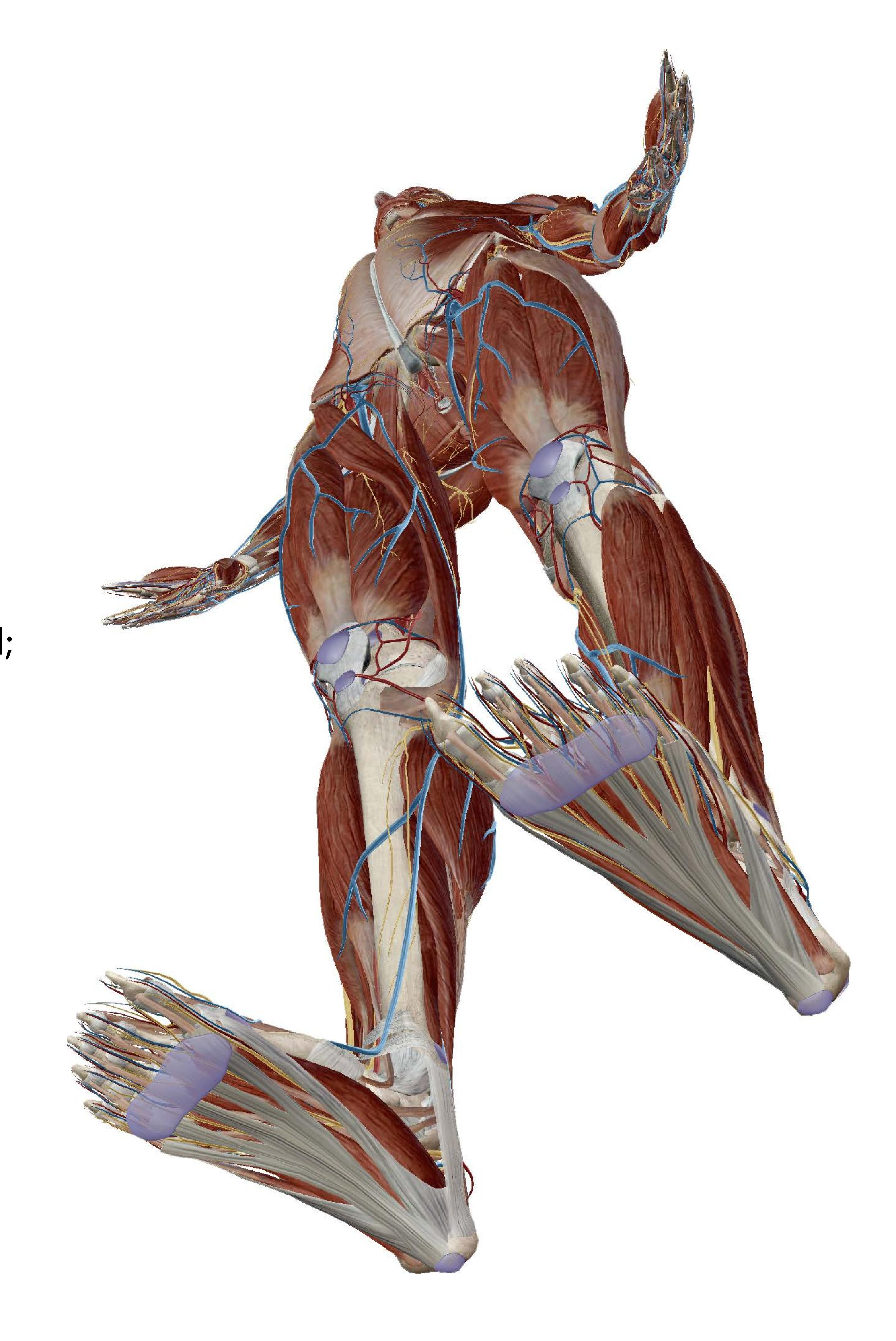

#### Deep

# Away from the surface of the body

www.visiblebody.com

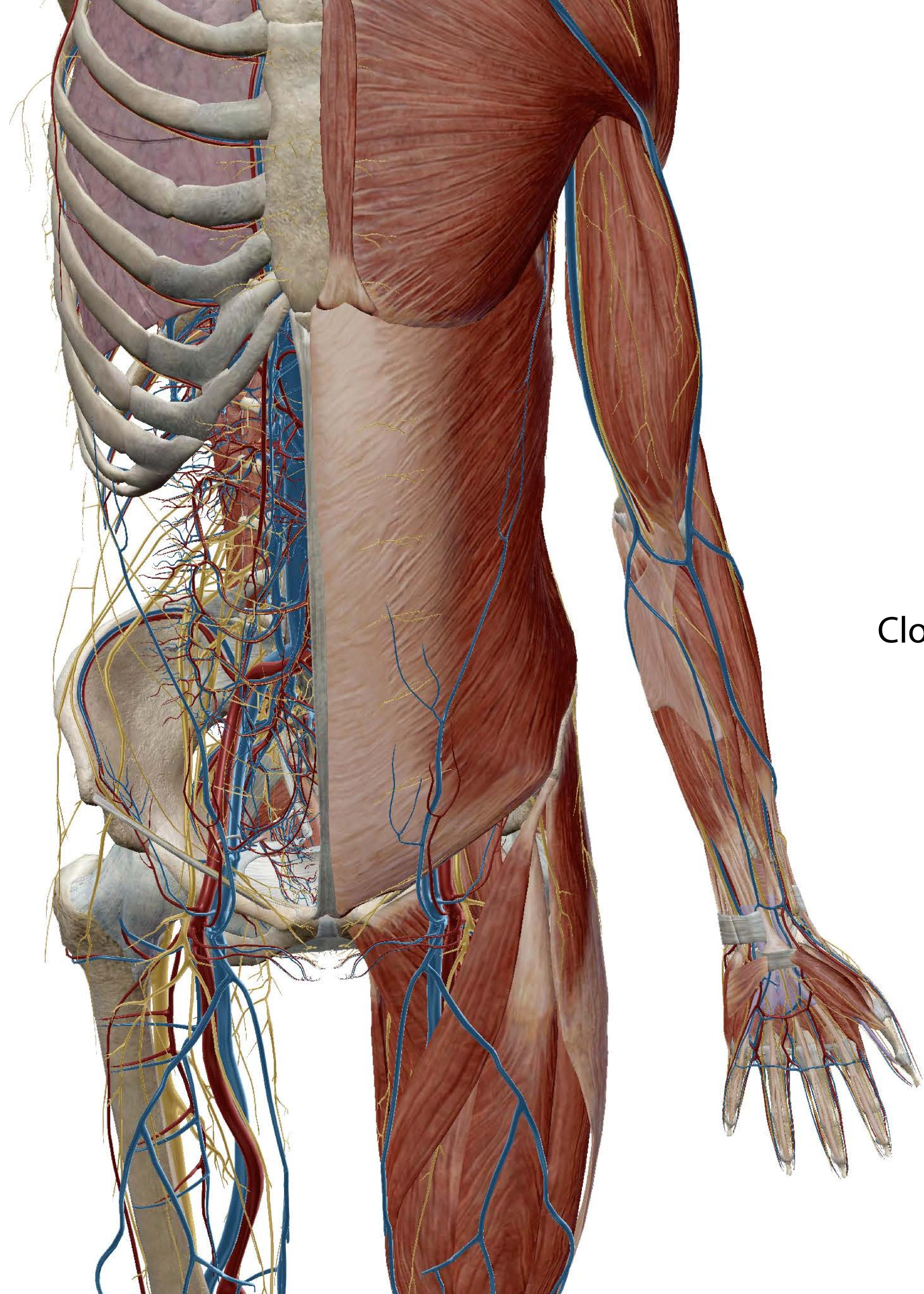

## **Superficial** Close to the surface of the body

#### Distal Farther from the origination of a structure.

www.visiblebody.com





#### Proximal Nearer to the origination of a structure.

#### When we study the parts of the body, we also study their relativity to planes. *Planes* are imaginary flat surfaces that pass through parts of the body.

We also study parts of the body in **sections**, which are cuts along a certain plane.



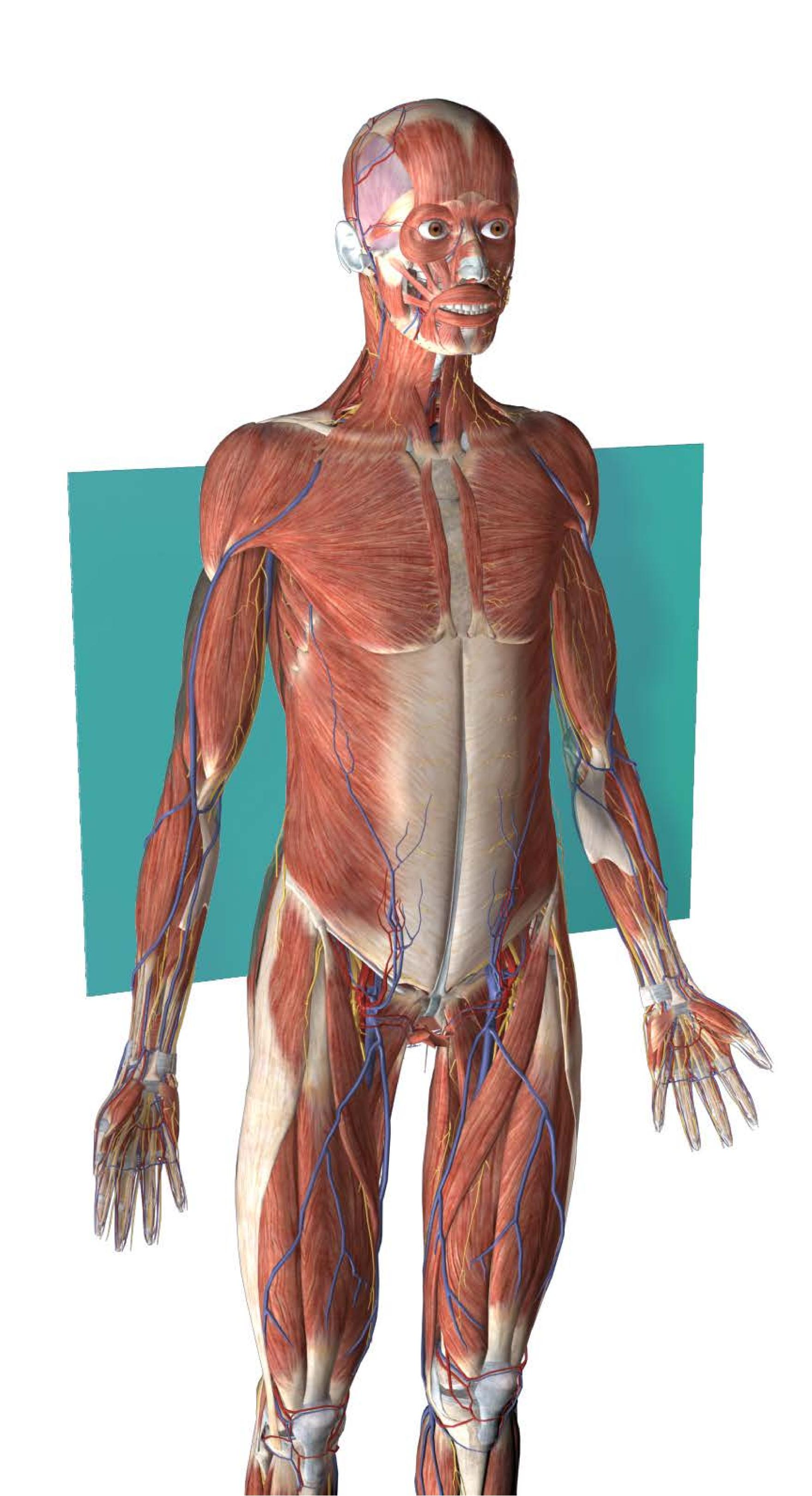

Frontal (coronal) plane: Divides the body into front and back portions.

# **Tranverse plane:** Divides the body into superior (upper) and inferior (lower) portions.

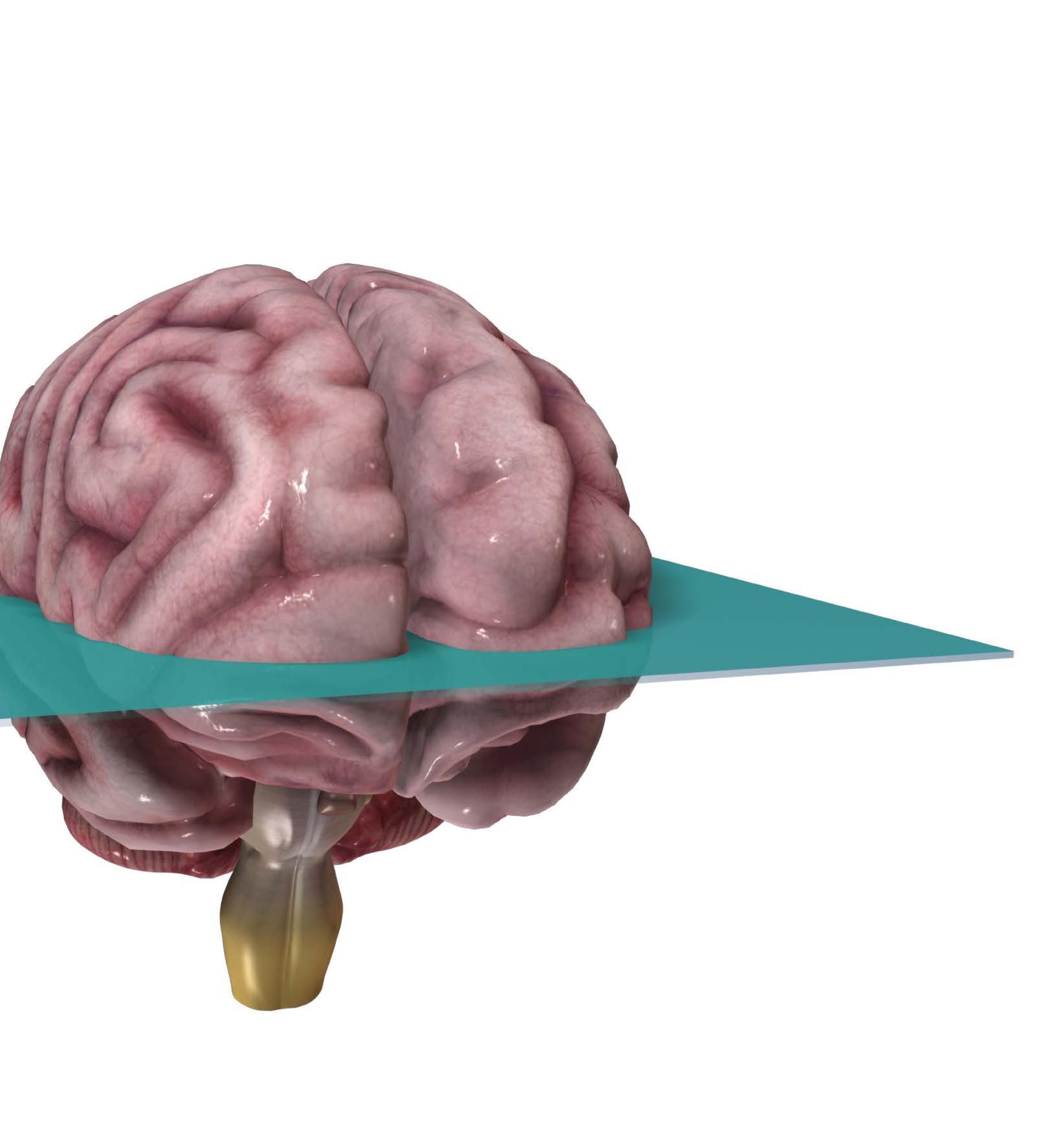

# **Oblique plane:** Passes through a structure or the entire body at an angle.

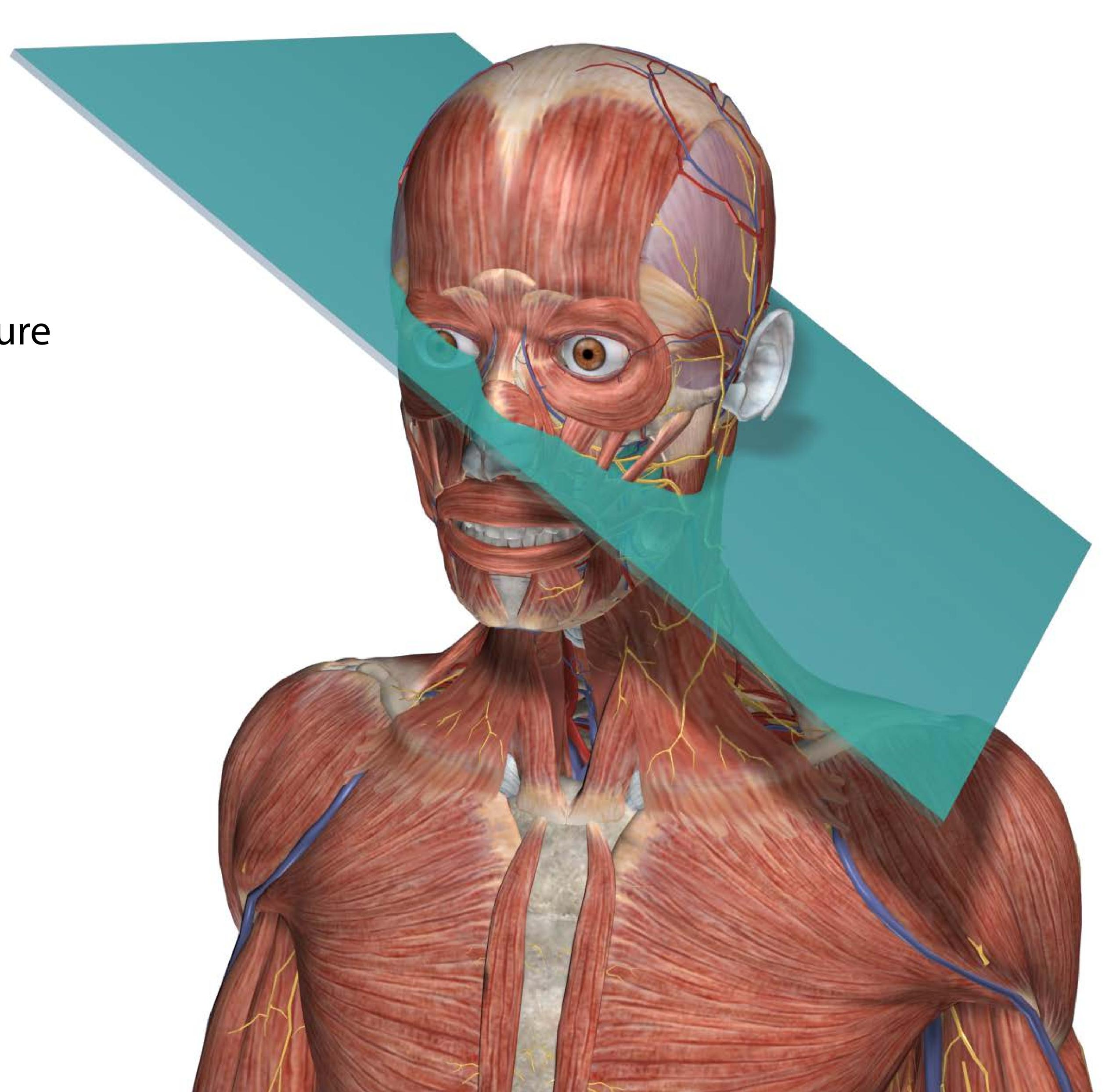

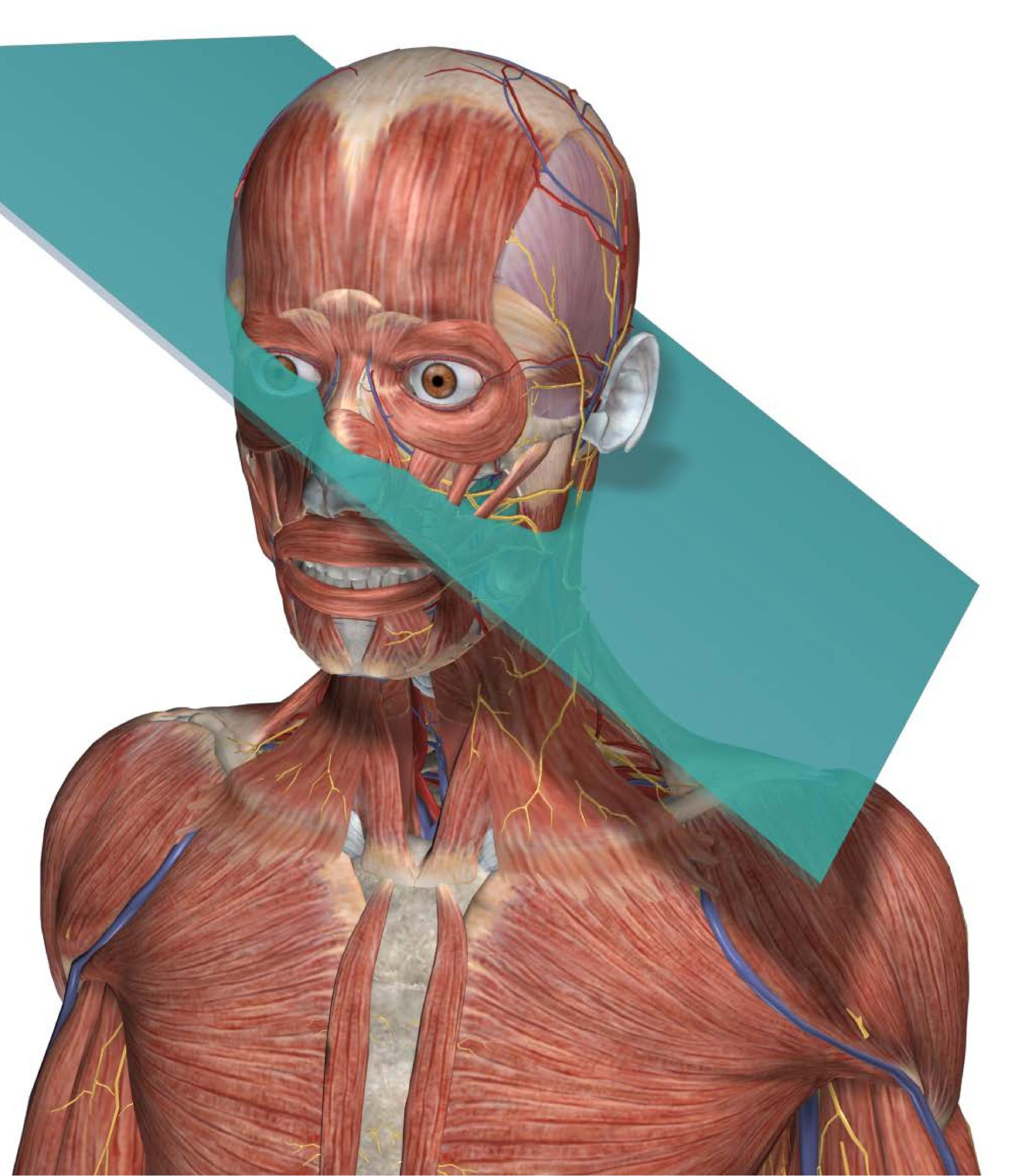

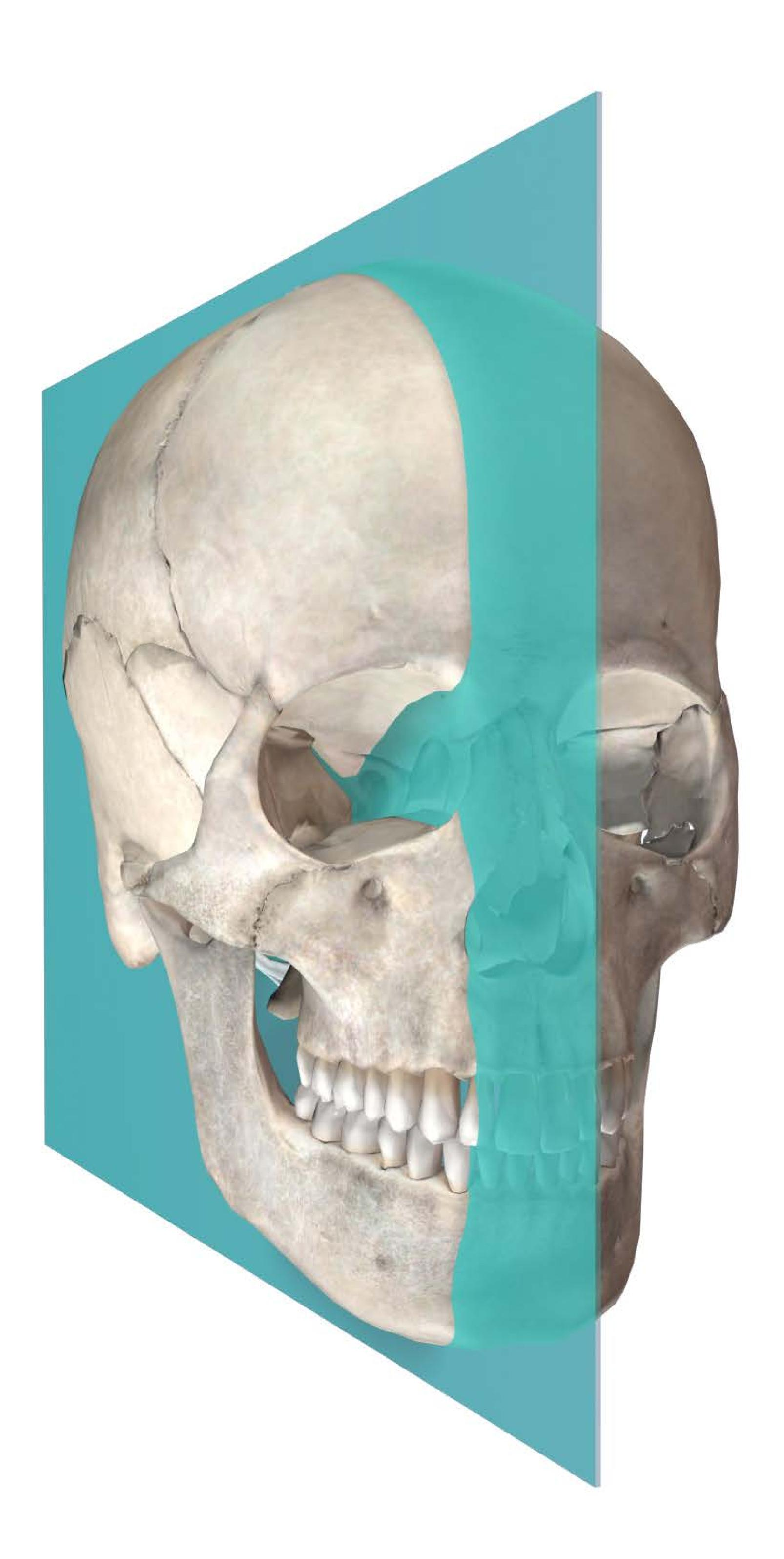

# **Sagittal plane:** Divides a structure or the body vertically into right or left portions.

## **Review and Practice**

Okay, we've thrown a lot of terms at you over the course of this eBook. Time to see what you remember.

#### **Positions and directionals:**

Anterior: At or near the front of the body.
Posterior: At or near the back of the body.
Midline: Imaginary vertical line dividing the body equally.
Superior: Toward the head, upper part of a structure.
Inferior: Away from the head, lower part of a structure.
Lateral: Farther from midline.
Medial: Nearer to midline.
Proximal: Nearer to the origination of a structure.
Distal: Farther from the origination of a structure.
Superficial: Close to the surface of the body.
Deep: Away from the surface of the body.

#### **Commonly used planes:**

**Frontal (or coronal):** Divides the body into anterior (front) and posterior (back) portions.

Transverse (or horizontal): Divides the body into superior (upper) and inferior (lower) portions.
Sagittal: Divides the body vertically into right and left sides.
Midsagittal: Divides the body vertically into equal right and left sides.

**Parasagittal:** Divides the body vertically into unequal right and left sides.

**Oblique:** Passes through the body at an angle.

cally into unpaulal right

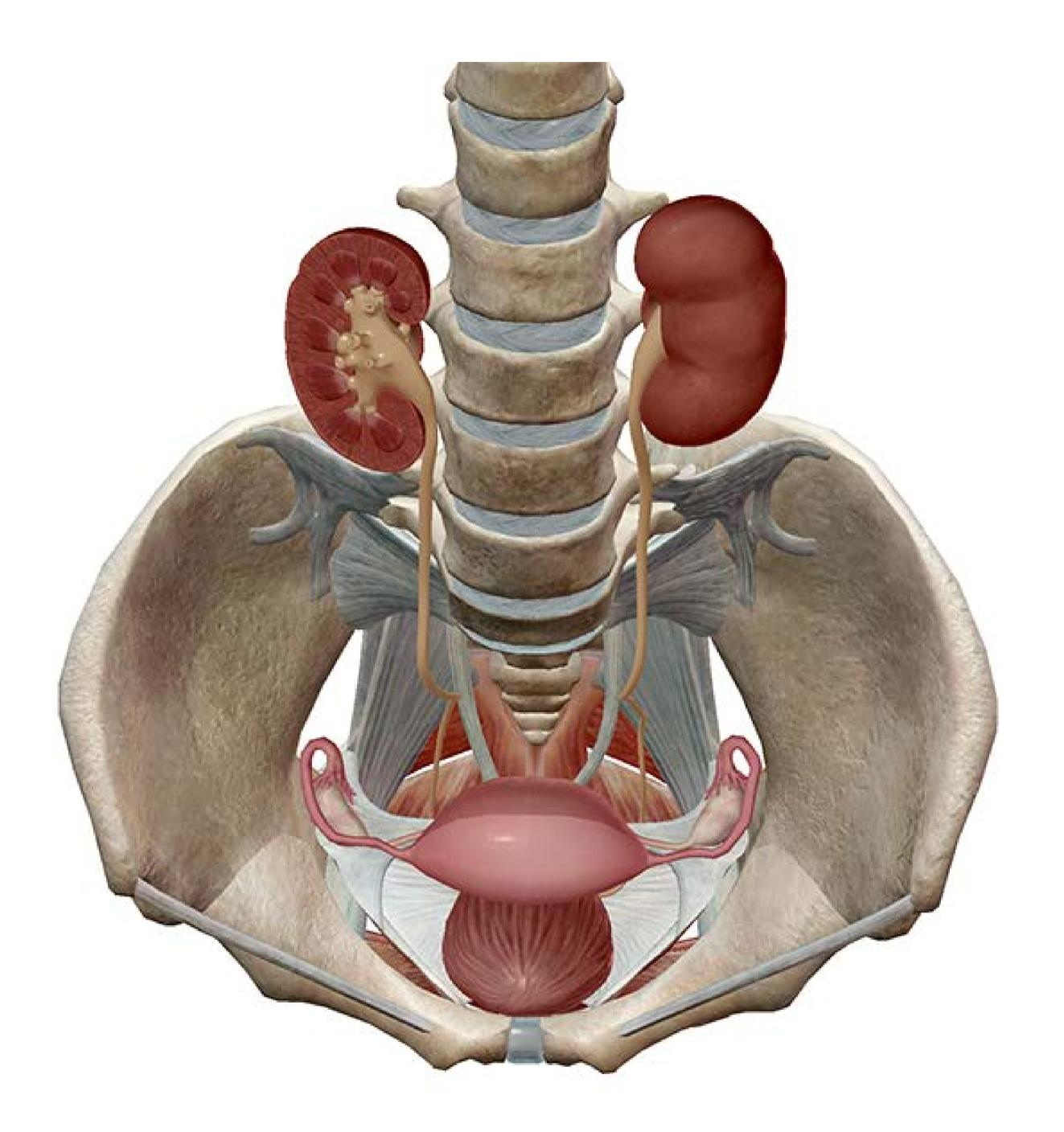

This is a \_\_\_\_\_ view.

a. posterosuperior b. anterosuperior c. superior d. midsagittal

Answer: b

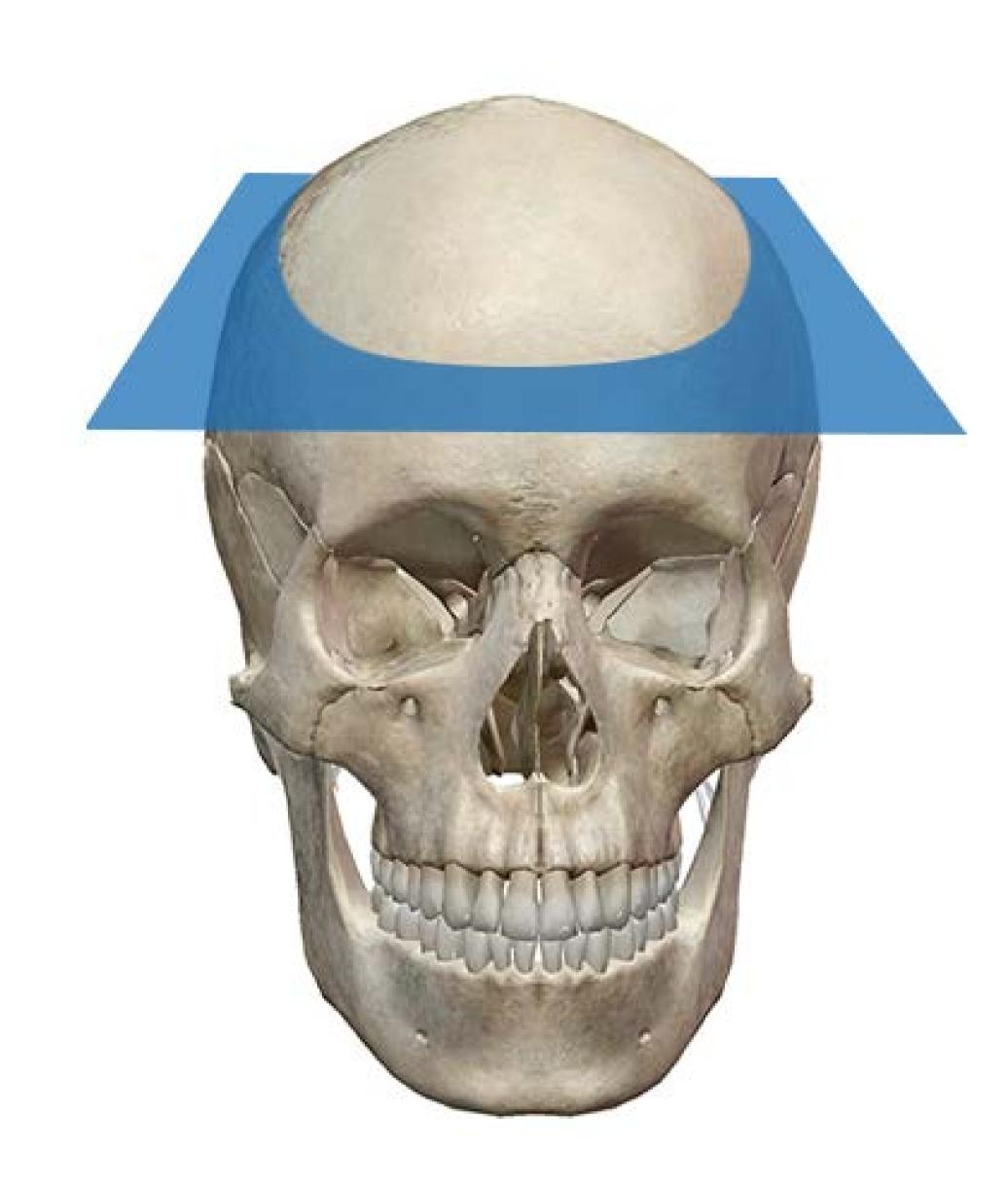

#### This is a \_\_\_\_\_

a. frontal b. parasagittal c. midsagittal

d. transverse

h :19w2nA

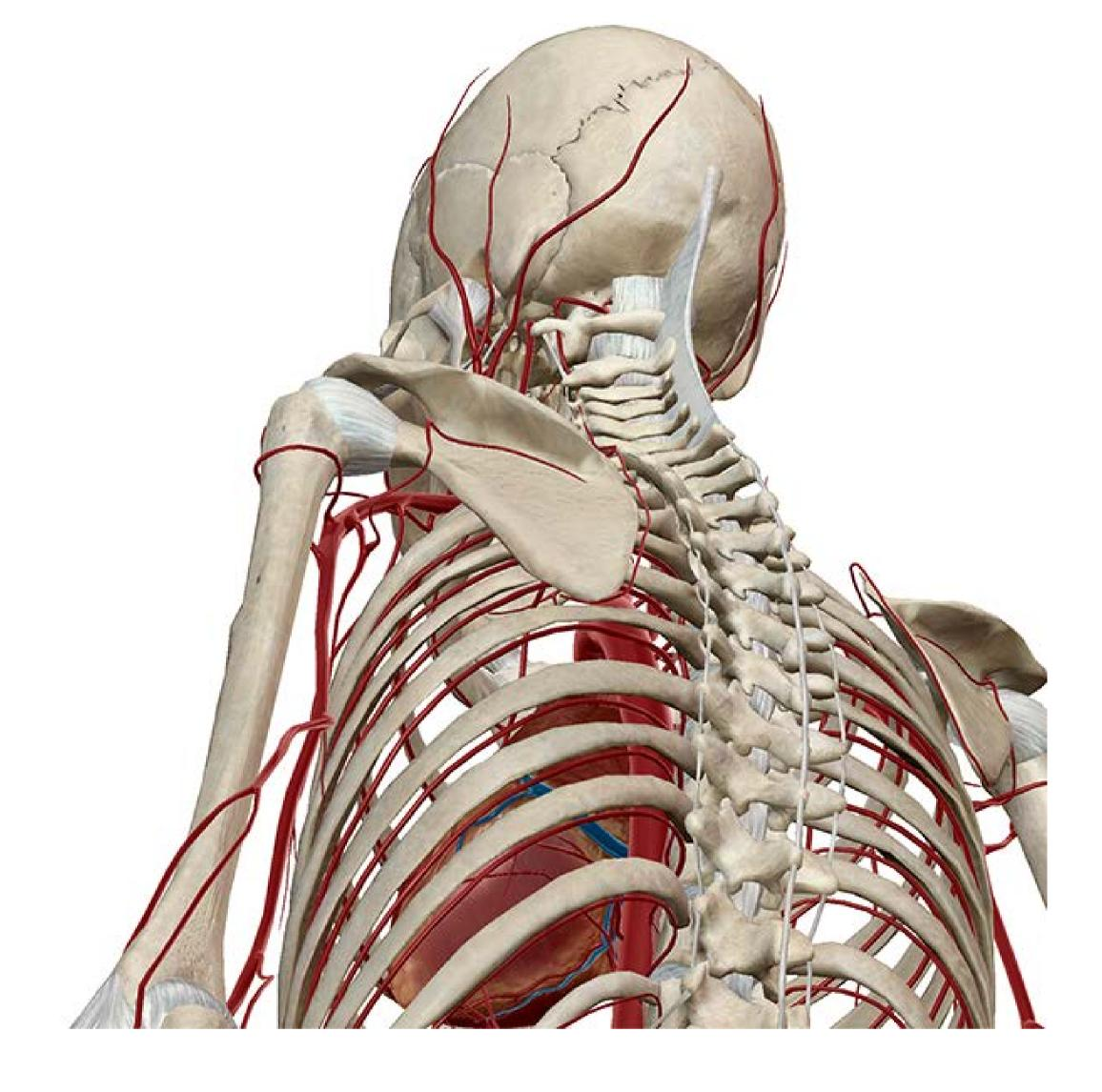

view.	This
	a.
	b.
	<b>C.</b>

Answer: c

is is a \_\_\_\_\_ view.

. inferior back posteriosuperior posterioinferior d. midline

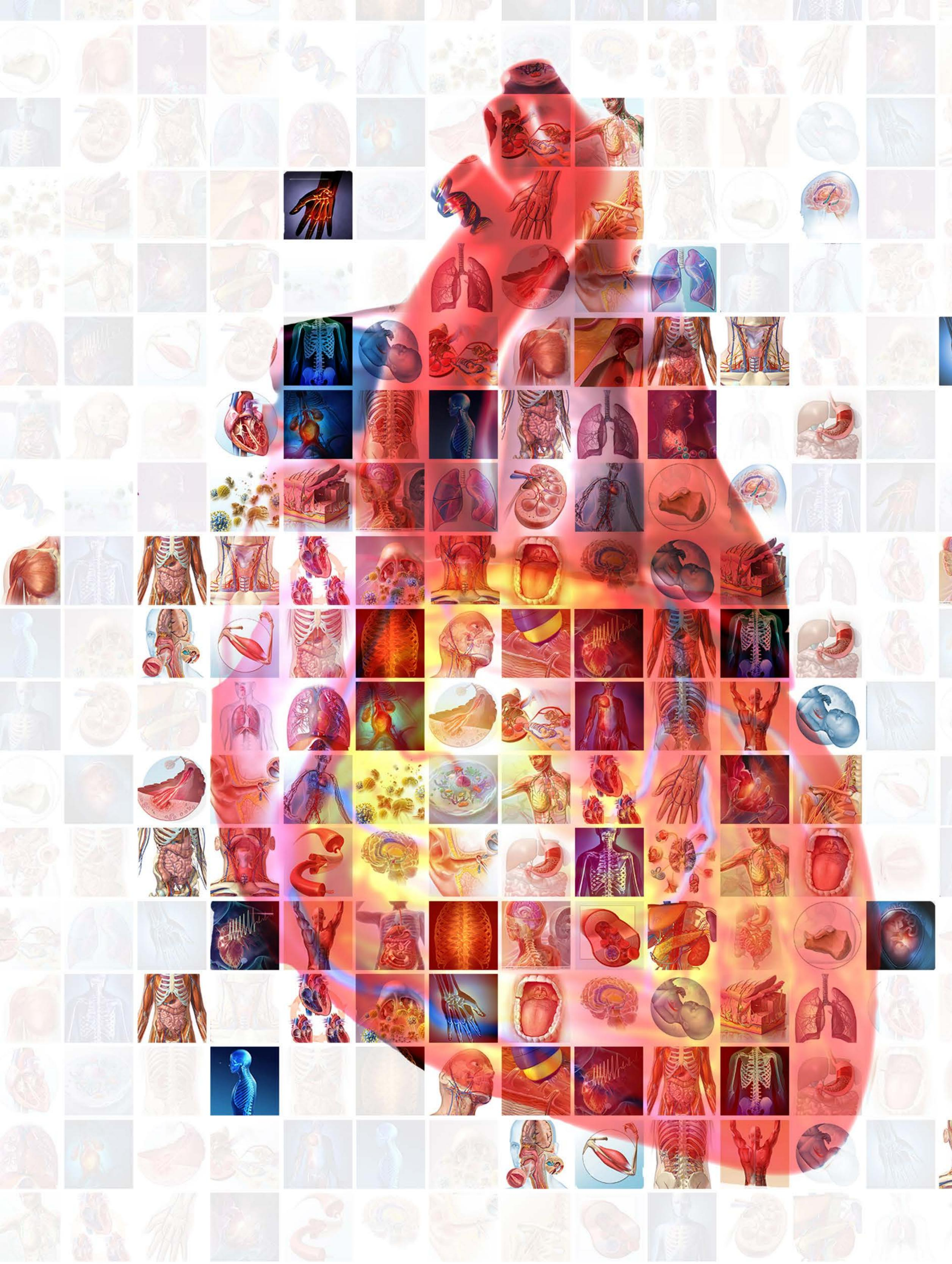

# VISIBLE BODY®

## Free instructor trial!

## Free anatomy study tools!