



Comparison of Silverlon® Dressing to Xeroform™ Gauze in the Treatment of Skin Graft Donor Site Wounds

Michael C Albrecht, MD, Evan Renz, MD Leopoldo C Cancio, MD, Christopher E White, MD, Lorne H Blackbourne, MD, Kevin Chung, MD, Eric E Horvath, DO Peggy Bielke, RN, David Baer, PhD, Steven E Wolf, MD, John B Holcomb, MD
 U.S. Army Institute of Surgical Research, Fort Sam Houston, TX

The use of Army medical and/or other Army records in the preparation of this material is acknowledged, but is not to be construed as implying official Department of the Army approval of the conclusions presented.

Introduction

- Availability of autogenous skin is central in management of burn wounds. Larger burns require frequent re-harvesting of donor autograft to achieve complete wound coverage.



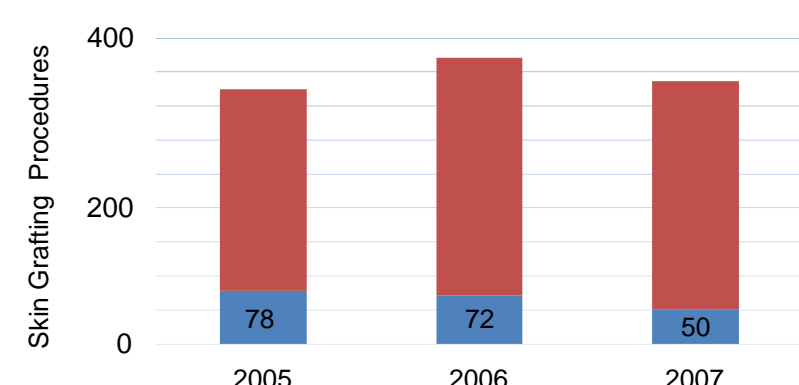

Over the previous 3 years at the USAISR, an average of 17% of all excision and grafting procedures involved re-harvesting of donor sites

- Xeroform gauze (Tyco Healthcare Group, Mansfield, MA) is the standard skin graft donor site dressing at many burn centers although many products have been proposed as an improvement on this basic method.
- Silverlon (Argentum, Willowbrook, IL) is a silver impregnated wound dressing which is widely used in the treatment of partial thickness burns. We hypothesized that Silverlon would improve wound healing and decrease pain when compared to Xeroform.

Methods

- We conducted a prospective, randomized, patient controlled study comparing the rate of re-epithelialization, pain, and cost of donor site wounds treated with Xeroform or Silverlon.
- From December 2005 – March 2007, all patients admitted to the USAISR Burn Unit were screened for enrollment.
- Exclusion Criteria**
 - Age < 18 years
 - TBSA > 30% burn
 - Critical illness requiring mechanical ventilation or vasoactive medications
 - Premorbid major medical problems or medications affecting wound healing
 - Unavailability of two anterior, symmetrically located donor sites, not previously harvested
 - Inability of subject to consent
 - Pregnancy
- Eligible patients had symmetrically paired donor sites harvested by the same surgeon using a standardized technique.
- Subjects received both the control (Xeroform) and study (Silverlon) dressings, randomized to each donor site.
- Wounds were assessed daily for healing, pain, and inflammation.
- Additional data was collected on cost and nursing time, outpatient scar quality, and cosmetic appearance by blinded comparison of digital photographs.
- Wilcoxon Signed-Rank Test or Paired T Test were used to measure differences for each endpoint in the two groups.

Results

- Eighteen subjects completed the study.
- The average time to wound healing was decreased with Silverlon, 10.2 ± 1.63 days (mean ± SD) compared to Xeroform, 11.4 ± 1.57 days (p<0.05). (Fig. 1)
- Pain scores were significantly lower on the Silverlon side on post operative days 1-3 (Fig. 2) Overall pain scores were significantly lower with Silverlon (2.04) compared to Xeroform (2.66) as well (p<0.05).
- There were no differences with inflammation indices or infection rates between the two dressings. At the time of outpatient follow-up (mean post operative day 48), scar quality was similar as determined by Burn Scar Assessment Score (Fig. 3) and by an independent and blinded reviewer (Fig. 4).
- Material and labor costs were higher for the Silverlon dressing. (Fig. 5)
- Subjects preferred the Silverlon dressing or had no preference of one dressing over the other 77% of the time.

Demographics

Age	26.6 years (20-45)
Gender	All male subjects
%TBSA Burn	8.5% (2-20%)
Military	12 subjects

Wound Healing



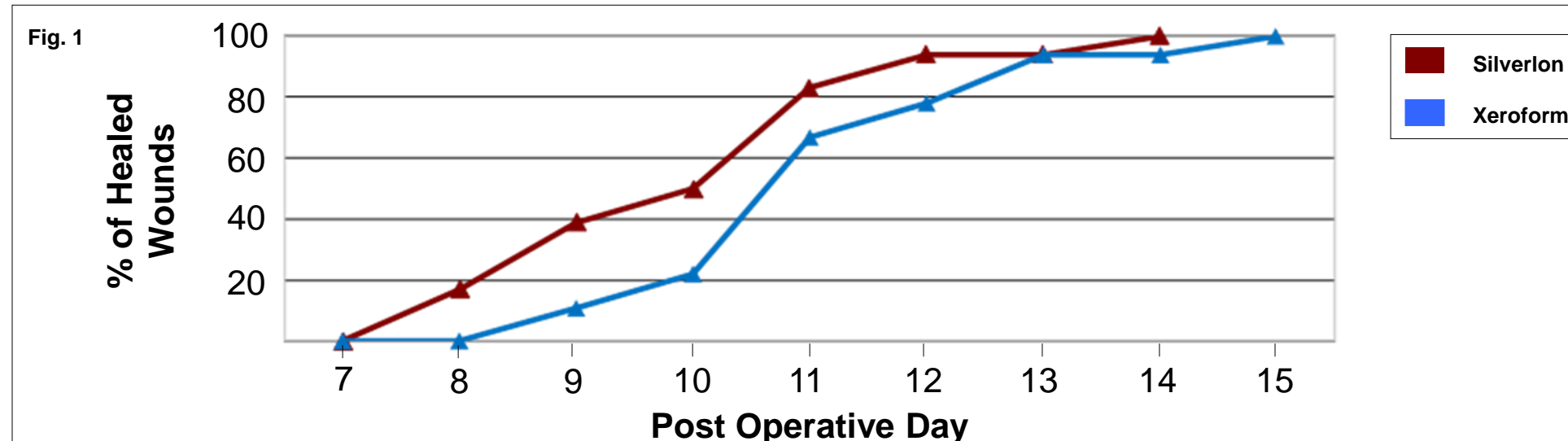

Pain



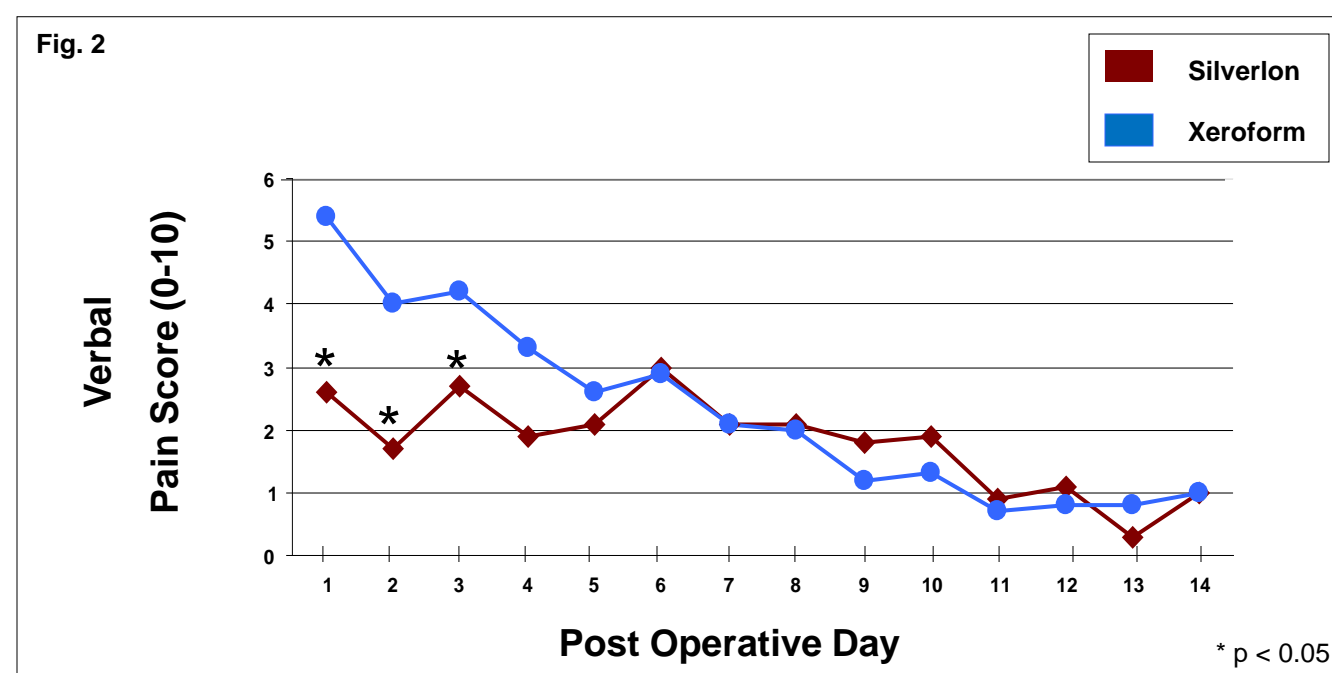

Scar Quality

Fig. 3 Burn Scar Assessment

	Silverlon	Xeroform	p
Vascularity (0-3)	1.75	1.50	.26
Pliability (0-5)	0.56	0.63	.78
Height (0-4)	0.31	0.19	.42
Composite Score (0-12)*	2.63	2.31	.43

Fig. 4 Blinded Photographic Review

	Silverlon	Xeroform	p
Total Score (0-14)*	6.05	6.94	.10
Better Overall Cosmetic Result †	7	8	.81

* Lower score more closely resembles native skin
 † "No difference" in 3 subjects

Cost

Fig. 5a: Material Cost

	Cost (per cm2)*	Avg size used (cm2) †	Cost (per subject)**
Silverlon	\$0.073	328.7	\$23.99
Xeroform	\$0.0013	363.5	\$0.47

* Institutional cost
 † No difference in amount of each dressing used per subject (p=0.64)

Fig. 5b: Labor Cost

Dressing	Nursing Time** (mins/subject/day)
Silverlon	6.1
Xeroform	1.8

** p < 0.001

Overall Preference



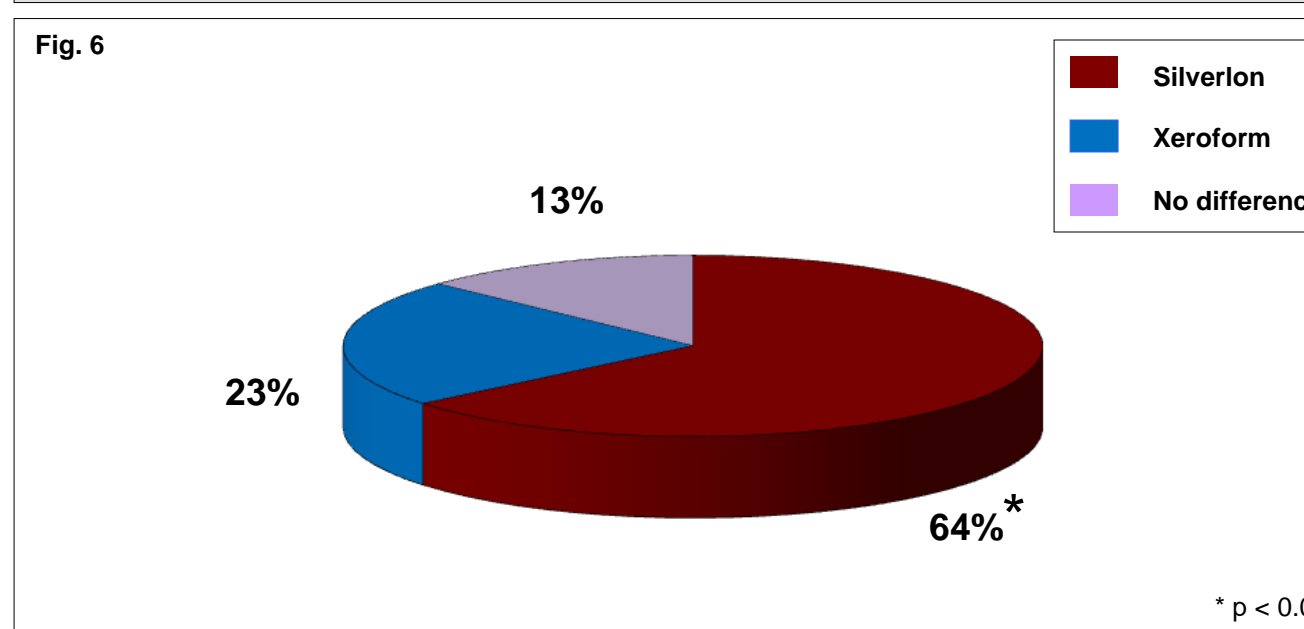

Appearance of Wound



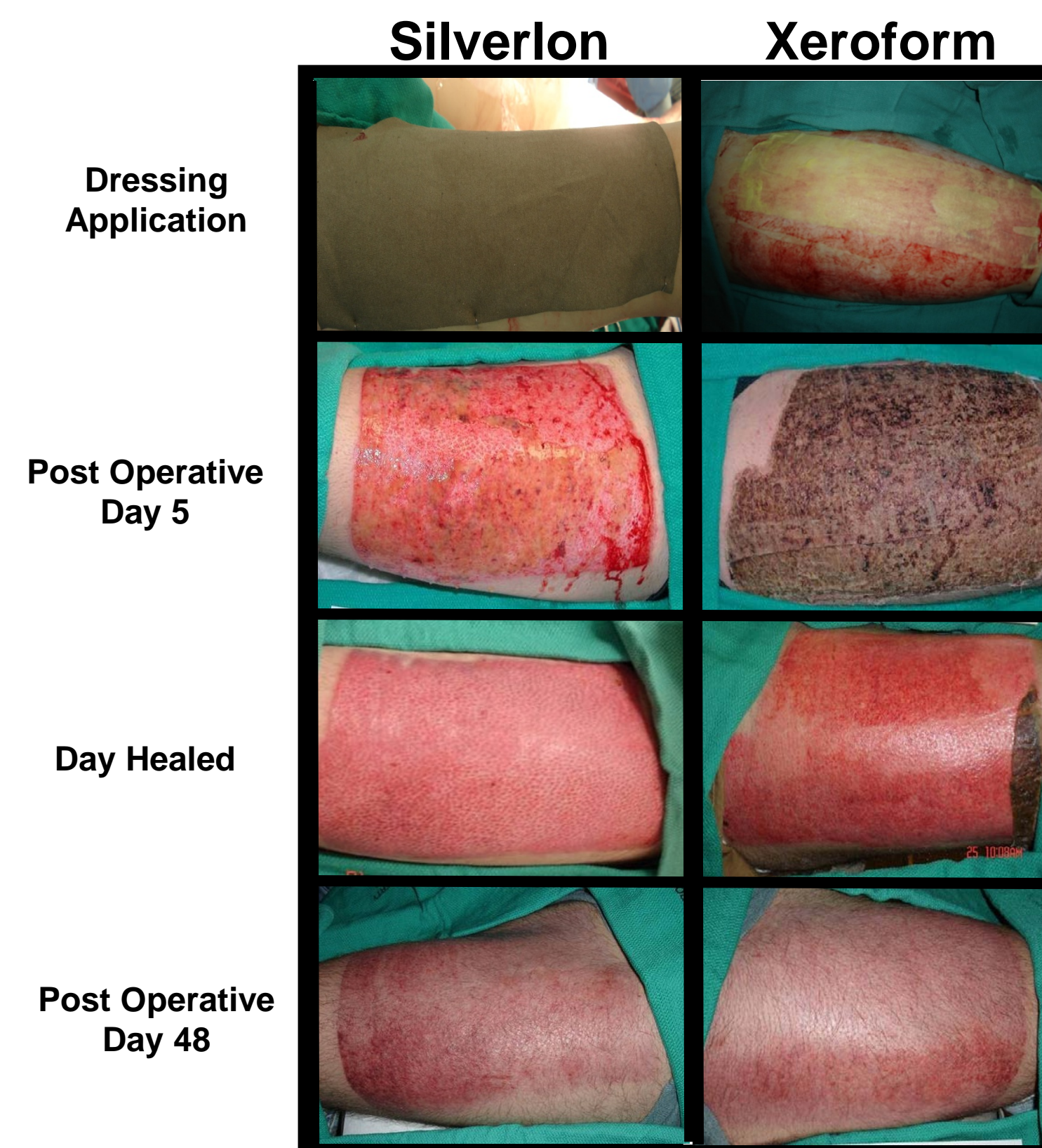

Conclusion

- Split thickness donor site wounds treated with Silverlon healed significantly faster than those treated with Xeroform, albeit at greater monetary costs.
- Silverlon also provided better initial post operative and overall analgesia with respect to donor site pain. Subjects preferred the Silverlon dressing the majority of the time.
- Because of the frequency of serial excision and grafting procedures in large burns and necessity of rapid donor site healing while minimizing discomfort to the patient, Silverlon appears to be a superior dressing compared to Xeroform in achieving these goals.

References

- Yeong EK, et al. *Improved Burn Scar Assessment with Use of New Scar-Rating Scheme*, Journal of Burn Care & Rehabilitation. 18(4):353-5
- Burn Scar Assessment*, BAMC OP 912, Dec 2002
- Holder IA, Durkee P, Supp AP, Boyce ST. *Assessment of a silver-coated barrier dressing for potential use with skin grafts on excised burns*. Burns. 29(5):445-8, 2003 Aug.